



BENEFICIARY FORM

Name: Faizan Khan

Age: 9 months

Sex: Male

Brief details about the Beneficiary:

Baby Faizan is 9 months old Heart Patient. He is suffering from congenital heart problem, Patent Ductus Arteriosus (PDA). The patient belongs to the economically backward section of society. His father is the only earning member in the family and works as a Driver in Rajasthan. There are four members in the family and his father's monthly income is Rs. 3500/-. Baby Faizan requires immediate closure of PDA to save his life. The treatment is going to be done in Sir Ganga Ram Hospital, New Delhi, under the supervision of Dr. Neeraj Aggarwal, MD, (Peds), FNH, RGUHS (Pediatric Cardiology) and Dr. Mridul Agarwal, MD (Peds.), FNB (Pediatric Cardiology). The total estimate is Rs. 1,10,000/- for the surgery. His family is not in position to bear the expenses of his treatment.

About the Family

Father's Name	Azad Khan	Age	24	Edu	-	Occ.	Driver
Mother's Name	Shabnam Bano	Age	21	Edu	10 th (F)	Occ.	Housewife
Family Members	4	No. of Children	1	No. of school going			None
Earning Members	1	Monthly Income (Rs)	3500/-	Belongs to			Rajasthan

Medical Treatment

Hospital / Institution's Name :	Sir Ganga Ram Hospital
Address	Sir Ganga Ram Hospital Marg, Old Rajinder Nagar, New Delhi-110060
Diagnosis	Congenital Heart Disease (PDA)
Treatment required	Device Closure (Cardiac Procedure)
O.P.D. / Reg. No.	11347/16 (PCSID)
Total (apprx.) expense of treatment / surgery (Rs)	1,10,000/-

The Total Estimate given by

Dr. NEERAJ AGGARWAL
MD (Peds) FNH, RGUHS (PED. CARD.)
DMC-25394
CONSULTANT PEDIATRIC CARDIOLOGIST
DEPTT. & PEDIATRIC CARDIAC SCIENCES
SIR GANGA RAM HOSPITAL
NEW DELHI-110060

Sign. of Doctor with Stamp

Reason for which sponsorship required:

Surgery

✓

Treatment

Declaration

I hereby declare that the information given above is true and I am not in position to afford the treatment expenses

FATHER :- अज्जद खान

Signature of Parents / Guardian

Authorised Signatory (Diya India Foundation)



Sir Ganga Ram Hospital

Department of Pediatric Cardiac Sciences



DR. NEERAJ AGGARWAL

MD, (Peds), FNH, RGUHS (Pediatric Cardiology)
Consultant Pediatric Cardiologist
Mobile : 9818991620
E-mail : drneeraj_12@yahoo.co.in
DMC Regn No. : 25394

Dr. MRIDUL AGARWAL

MD (Peds), FNB (Pediatric Cardiology)
Consultant Pediatric Cardiologist
Mob. : 9873850421
E-mail : drmridul@hotmail.com
DMC Regn No. : 35769

Date: 02.05.2016

To,
Diya India Foundation
New Delhi

Dear Sir/ Madam

The patient Master Faizan Khan 9 months old S/o Mr. Azad Khan R/o Bhamti Pura Dhaul Pur Rajasthan, has been examined by me. He has congenital heart disease, which requires heart surgery. The total cost of procedure will be approximately Rs. 1, 10,000/- (One Lakh Ten Thousand Only).

This family require financial assistance for same so kindly help them in all possible way

Regards,


Dr. Neeraj Aggarwal

MD (peds), FNH RGUHS (Pediatric Cardiology)
Consultant Pediatric Cardiologist

Dr. NEERAJ AGGARWAL
MD (Peds) FNH, RGUHS (PED. CARD.)
DMC-25394
CONSULTANT PEDIATRIC CARDIOLOGIST
DEPTT. & PEDIATRIC CARDIAC SCIENCES
SIR GANGA RAM HOSPITAL
NEW DELHI-110 060



Sir Ganga Ram Hospital

Department of Pediatric Cardiac Sciences



Camp

DR. NEERAJ AGGARWAL

MD, (Peds), FNH, RGHHS (Pediatric Cardiology)
Consultant Pediatric Cardiologist
Mobile : 9818991620
E-mail : drneeraj_12@yahoo.co.in
DMC Regn No. : 25394

Dr. MRIDUL AGARWAL

MD (Peds), FNB (Pediatric Cardiology)
Consultant Pediatric Cardiologist
Mob. : 9873850421
E-mail : drmridul@hotmail.com
DMC Regn No. : 35769

Faizan
2 marks / M / S 6 kg

24/4/18

Aggravated - CV.
f77.
comp/01.

finished.

cont Mavari H.

1/02

POA with CNA

N 60

formal 0.3-1-0.1

Nam

DR. ANURAG JAIN

M.B.B.S., M.D. (Medicine)
Physician & Cardiologist
REG. No. : MCI-IMR/08/354



डा. अनुराग जैन

एम.बी.बी.एस., एम.डी. (मेडिसिन)
फिजीशियन एवं कार्डियोलोजिस्ट
e-mail : dranurag1201@gmail.com

Name: - Mst. Faizan
Referred By: - Dr. Sunil Kohli

Age: - 6½ Month, Male

Date: - 16-03-2016

Function :-
Normal RV & LV function

Pericardium :-
Normal Pericardium

No Coarctation detected

Shunts :- (~2.4 mm) Patent Ductus Arteriosus (PDA); L→R flow.
(Peak gradient across PDA- 62.0 mmHg)

Doppler
Normal MV Velocity/ TV Velocity
Normal AV Velocity/ PV Velocity

No Mitral regurgitation/ No Tricuspid regurgitation
No Aortic regurgitation/ No Pulmonary regurgitation

Final Impression :-

(~2.4 mm) Patent Ductus Arteriosus (PDA); L→R flow.

Date: March 16, 2016

With best regards,

Dr. Anurag Jain
MD.
Cardiologist

[Note:-The test is a professional opinion only & not final diagnosis, should be correlated clinically .In case of disparity or confusion test can be repeated or a second opinion can be taken at higher center.]



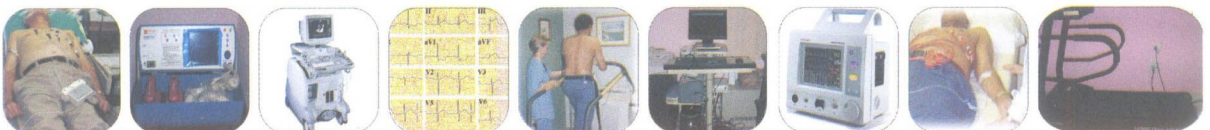

पता : 3, परिणय कुंज, डा. कमलेश टण्डन नर्सिंग होम के सामने, बाग फरजाना, आगरा (उ.प्र.) [Ph. : 0562-2850153, 9760011590]

Not Valid for Medicolegal Purpose



Date: March 16, 2016

Thanks *Dr. Sunil Kohli sir* for referring

Mst. Faizan, 6½ Month, Male for **PAEDIATRIC ECHO DOPPLER.**

Ht:- cm ; Wt.:- 5.3 Kg ; BSA :-

Respected sir the report is as follows:-

INTERPRETATION:-

Cardiac Position

Abdominal Situs Solitus
Laevocardia

Cardiac segments

Atrial Situs solitus
Normal Related great vessels
AtrioVentricular Concordance
Two patent AV Valve
Ventriculo Arterial Concordance
Veno Atrial Concordance

Veins and Atria

IAS intact
Normal Left Atrium (1.5 cm)
Normal Right Atrium

Atrioventricular Canal

Normal Mitral Valve
Normal Tricuspid Valve
Normal Aortic Valve
Normal Pulmonary Valve

Ventricles

Normal Left Ventricle (2.2 cm)
High normal Right Ventricle (1.5 cm)
IVS Intact



DR. ANURAG JAIN

M.B.B.S., M.D. (Medicine)
Physician & Cardiologist
REG. No. : MCI-IMR/08/354



डा. अनुराग जैन

एम.बी.बी.एस., एम.डी. (मेडिसिन)
फिजीशियन एवं कार्डियोलोजिस्ट
e-mail : dranurag1201@gmail.com

Name: - Mst. Faizan
Referred By: - Dr. Sunil Kohli

Age: - 6½ Month, Male

Date: - 16-03-2016

Function :-
Normal RV & LV function

Pericardium :-
Normal Pericardium

No Coarctation detected

Shunts :- (~2.4 mm) Patent Ductus Arteriosus (PDA); L→R flow.
(Peak gradient across PDA- 62.0 mmHg)

Doppler
Normal MV Velocity/ TV Velocity
Normal AV Velocity/ PV Velocity

No Mitral regurgitation/ No Tricuspid regurgitation
No Aortic regurgitation/ No Pulmonary regurgitation

Final Impression :-

(~2.4 mm) Patent Ductus Arteriosus (PDA); L→R flow.

Date: March 16, 2016

With best regards,

Dr. Anurag Jain
MD.
Cardiologist

[Note:-The test is a professional opinion only & not final diagnosis, should be correlated clinically .In case of disparity or confusion test can be repeated or a second opinion can be taken at higher center.]



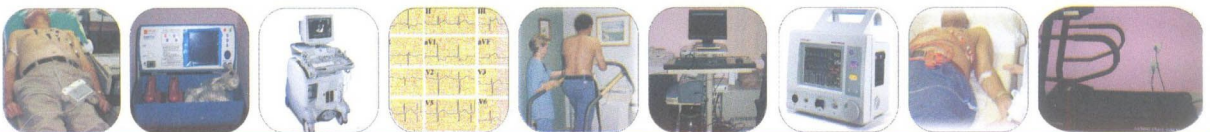

पता : 3, परिणय कुंज, डा. कमलेश टण्डन नर्सिंग होम के सामने, बाग फरजाना, आगरा (उ.प्र.) [Ph. : 0562-2850153, 9760011590]

Not Valid for Medicolegal Purpose





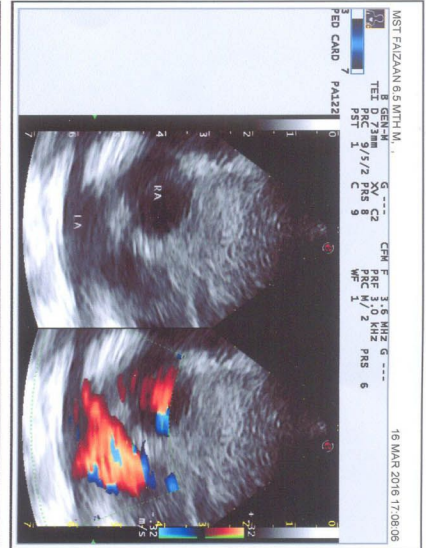

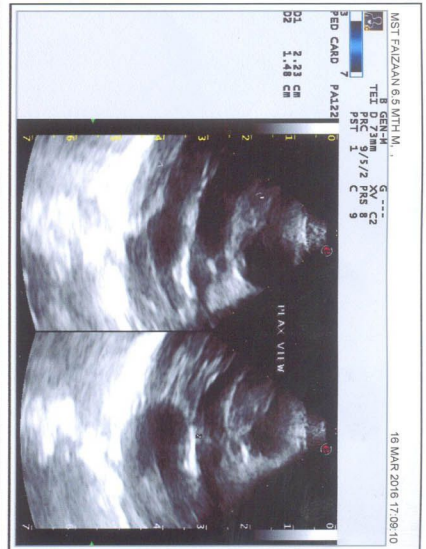

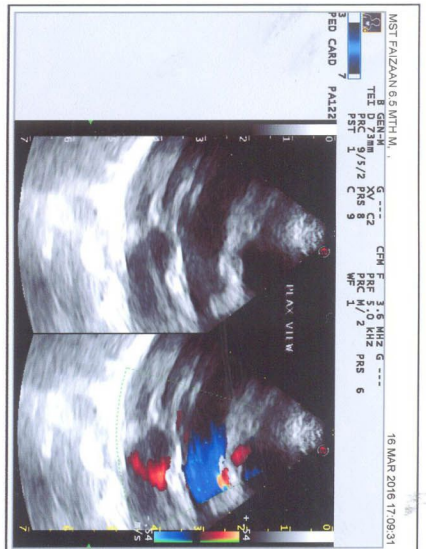

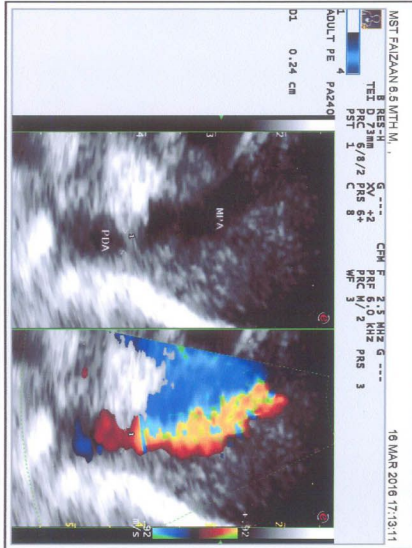

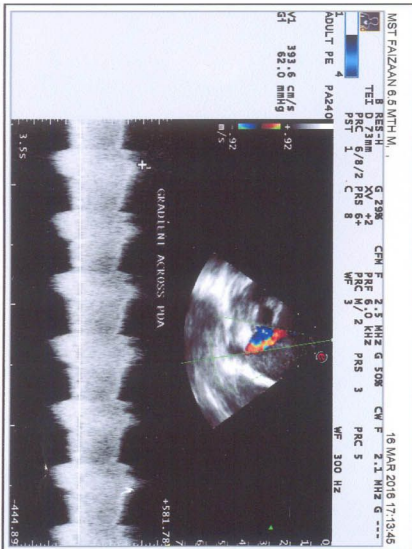

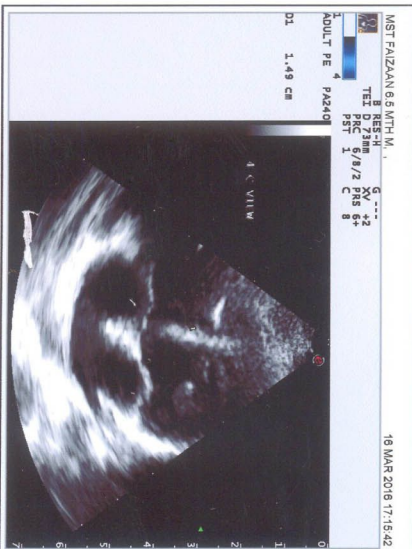

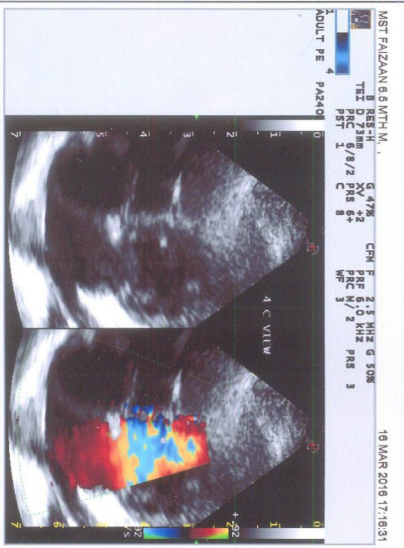

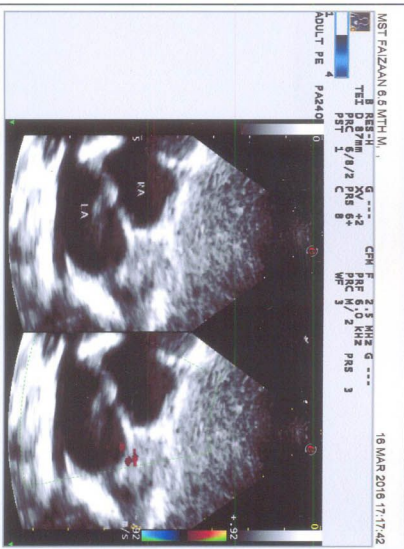

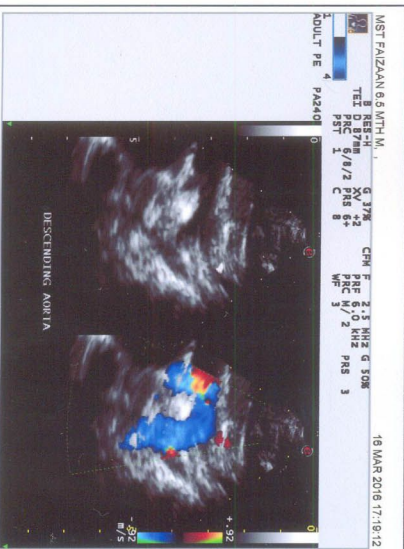

KOHLI CHILDREN HOSPITAL

"Care with Affection"



Dr. Sunil Kohli

डा० सुनील कोहली

M.B.B.S., M.D. (Paediatrics)
New Born & Child Specialist

Reg. No. : 30896

Clinic Reg. No. : UP/AGR/2004/AL-505

Dr. Monica Kohli

डा० मोनिका कोहली

M.B.B.S., M.D. (Paediatrics)
New Born & Child Specialist

Reg. No. : 32531

KCH Reg. No. : UP/AGR/2004/AL-506

Dr. Vanshika Kohli

डा० वंशिका कोहली

M.B.B.S.

Timing :

Morning : 9.30 to 2.00 PM

Evening : 6.00 to 8.00 PM

Contact : 9639562220

Clinic : Ajeet Nagar, Agra

Ph. : 2302070

**Hospital : 7, Laxman Nagar,
West Arjun Nagar,
Agra, Ph.:2302691**

Faizah

7/1/11

Dated 11/2/11

Agg

cash 4.800
M. 239.00

Year 10/11

8/11/11

11/2/11

11/2/11

11/2/11

Careless

11/2/11

11/2/11

रविवार बन्द Sunday Closed (सात दिन बाद दोबारा फीस ली जायेगी)

NOT FOR MEDICO LEGAL PURPOSE